



ESER ANNUAL SCIENTIFIC MEETING 2022

September 22-23, 2022 Pontifical Urbaniana University | Vatican City Rome, IT

Programme





Welcome words

Dear Colleagues and Friends,

It is a great pleasure and honor to welcome you to the Annual Meeting of the European Society of Emergency Radiology in Rome, Italy, being held from September 22-23, 2022.

These two years of pandemic have put a strain on our lives and our work but they have also taught us how we must be ready to face any kind of emergency. Emergency Radiology is at the heart of this challenge and our first in-person meeting since 2019 aims to offer the opportunity to catch up on hot topics in Emergency Radiology and on the most recent technological innovations in Emergency Imaging.

Furthermore, for the first time we will have the opportunity to meet with colleagues from the American Society of Emergency Radiology, in the joint session ESER meets ASER in order to share experiences.

The scientific programme will include educational lectures, interactive quiz cases, workshops that will count towards the European Diploma of Emergency Radiology (EDER), scientific presentations, educational exhibits and case report presentations that will be selected through a peer review of abstracts

The venue of the event is the Pontifical Urbaniana University, in an historic building within the Vatican City, in one of the most fascinating areas of Rome.

We look forward to providing you an unforgettable stay in the "Eternal City" and have no doubts you will leave having gained valuable radiological experience, new friends and great memories.

Vi aspetto a Roma

Sincerely yours

Raffaella Basilico ESER President



Content

Programme	4
Faculty	8
Abstracts	9
Scientific & Case Reports	14
CME Accreditation	17
Disclosure Statement	17
General Information	18
Sponsors	24
Industry Slots/Symposium	24



Thursday, September 22, 2022

_1	Lecture Room	Workshop R	oom
08:30 - 08:40	Opening		
08:30 - 11:15		:	
	Session 1: NEURO STROKE: from anatomy to treatment	9:30 - 10:45	Workshop 1: MSK emergencies: what not to miss
8:40 - 8:45	Moderators presentation C. Calli, M. Muto		M. de la Hoz Polo, F. Macrì
8:45 - 9:10	Ischemic Stroke: CT approach <i>I. Gunes Tatar</i>		Industry Workshop
9:10 - 9:35	Ischemic Stroke: MR approach C. Calli		,
9:35 - 10:00	Imaging-based selection for endovascular treatment in Stroke (MRI and CT) <i>M. Mut</i> o		
10:00 - 10:25	Pediatric ischemic stroke M. Severino		
10:25 - 10:45	Questions and Answers		
10:45 - 11:15			

11:15 - 13:00

11:15 - 11:20	Session 2: ULTRASOUND IN EMERGENCY Moderators presentation P. Ricci, C. Martinoli	11:15 - 13:30	Scientific & Case Reports Presentation Session 1 Moderator: M. de la Hoz Polo
11:20 - 11:40	Non traumatic pediatric emergencies: what's new? <i>R. Senasi</i>		
11:40 - 12:00	Multiparametric ultrasound in acute scrotum A. Agrawal		
12:00 - 12:20	US vs MRI in acute abdomen in pregnancy: pros and cons <i>C. McLeavy</i>		
12:20 - 12:30	Questions and Answers		
12:30 - 13:00	Quiz Cases R. Cianci		

13:00 - 13:30 Industry Symposium

Lecture Room

Workshop Room

13:30 - 14:00 Light lunch

14:00 - 14:30 ESER - Honorary Members Honorary member Lecture A. Blanco presents S. Wirth "ER trends"

14:30 - 16:15

Session 3: NEW TECHNOLOGIES IN ED

14:30 - 14:35 Moderators Presentation C. Catalano, M. Marti De Gracia
14:35 - 15:00 Dual Source CT: is it a valuable tool in emergency? J. Calvo Blanco
15:00 - 15:20 MRI: more relevant than ever? M. Patlas
15:20 - 15:40 Al: are we ready to use it in clinical practice? M. Huisman

14:30 - 15:30 EDER Workshop 2

Virtual autopsy
B. Seccia, L. Pascucci, D. Veri

Thoracic trauma
D. Chinchure

16:00 - 16:15 Gold Medalist Award

R. Rasilico presents M. Patlas

15:40 - 16:00 Questions and Answers

16:15 - 16:45 Coffee Break

16:45 - 18:15 Scientific & case Reports
Presentations Session 2
Moderator: R. Basilico



Friday, September 23, 2022

_	Lecture Room	Workshop R	Room
8:30 - 10:45			
	Session 4: THE RADIOLOGIST AND ICU: IS IT A NIGHTMARE?	8:30 - 9:30	EDER Workshop 3: Gynecologic emergencies
8:30 - 8:35	Moderators Presentation A. Laghi, K. H. Nieboer		Pre-operative A. Agrawal
8:35 - 9:00	Respiratory distress: pearls and pitfalls A. R. Larici		Post-Operative B. Gui
9:00 - 9:25	Post-cardiosurgery complications L. Natale		b. our
9:25 - 9:50	Acute Abdomen in ICU M. Scaglione		
9:50 - 10:10	Questions and Answers		
10:10 - 10:45	Quiz cases A. Blanco Barrio		
11:10 - 12:30			
	Session 5: ESER MEETS ASER	11:30 - 12:30	EDER Workshop 4
11:10 - 11:15	Moderators Presentation R. Basilico C. Calli		Non traumatic abdominal emergencie tricky cases
11:15 - 11:45	Appropriateness criteria in Emergency Radiology J. Omari Johnson, ASER President-Elect		A. Platon, M. Erturk
11:45 - 12:15	Challenges of running an Emergency Radiology Service in North America S. Chong, ASER 2nd Vice President		

12:30 - 13:00 ESER - Honorary Members

Honorary member lecture C. Calli presents F. Berger

"Acute aortic syndrome: tips and tricks"

13:00 - 13:30 Industry Symposium

Lecture Room

Workshop Room

13:30 - 14:20 Light lunch

14:20 - 14:30 Industry space

14:30 - 15:00 ESER - Honorary members
Honorary member lecture
R. Basilico presents E. Dick
"How to deal with bullying in the department"

15:00-17:15

10100 11110			
15.00 15.05	Session 6: FOLLOW UP OF TRAUMATIC INJURIES: CT or not CT?	15:00 - 16:30	Scientific & Case Reports Presentation Session 3
15:00 - 15:05	Moderators Presentation R. lezzi, D. Chinchure		Moderator: E. Dick
15:05 - 15:25	Traumatic Brain injury K. H. Nieboer		
15:25 - 15:45	Body imaging CT U. Linsenmaier		
15.45 - 16:05	US J. El Khatib Nunez		
16:05 - 16:25	MRI F. lacobellis		
16:25 - 16:35	Questions & Answers		
16:35 - 17:00	Quiz cases M. Di Serafino		
17:00 - 17:15	AWARDINGS R. Basilico , C. Calli		
Closing Rema	ırks		



ESER 2022 Faculty

Anjali Agrawal (New Dehli, India)

Raffaella Basilico (Chieti, Italy)

Ferco Berger (Toronto, Canada)

Ana Blanco Barrio (Murcia, Spain)

Cem Calli (Izmir, Turkey)

Juan Calvo Blanco (Oviedo, Spain)

Carlo Catalano (Rome, Italy)

Dinesh Chinchure (Singapore, Asia)

Suzanne Chong (Indianapolis, USA)

Roberta Cianci (Chieti, Italy)

Marcela de la Hoz Polo (London, UK)

Elizabeth Dick (London, UK)

Marco Di Serafino (Naples, Italy)

Jorge El Khatib Nunez (Madrid, Spain)

Mehmet Erturk (Istanbul, Turkey)

Benedetta Gui (Rome, Italy)

Idil Gunes Tatar (Brussels, Belgium)

Merel Huisman (Nijmegen, Netherlands)

Francesca Iacobellis (Naples, Italy)

Roberto lezzi (Rome, Italy)

Andrea Laghi (Rome, Italy)

Anna Rita Larici (Rome, Italy)

Ulrich Linsenmaier (Munich, Germany)

Francesco Macrì (Geneve, Switzerland)

Milagros Marti de Gracia (Madrid, Spain)

Carlo Martinoli (Genoa, Italy)

Cristopher McLeavy (Liverpool, UK)

Vittorio Miele (Florence, Italy)

Mario Muto (Naples, Italy)

Luigi Natale (Rome, Italy)

Koenraad Hans Nieboer (Brussels, Belgium)

Jamlik-Omari-Johnson (Atlanta, Georgia, USA)

Luca Pascucci (Chieti, Italy)

Michael Patlas (Hamilton, Canada)

Alexandra Platon (Geneve, Switzerland)

Paolo Ricci (Rome, Italy)

Mariano Scaglione (Sassari, Italy)

Barbara Seccia (Chieti, Italy)

Ramdas Senasi (Hull, UK)

Mariasavina Severino (Genoa, Italy)

Daniele Veri (Chieti, Italy)

Stefan Wirth (Villingen-Schwenningen, Germany)

Abstracts

- 1 C.R. Acute Chest Pain in a 14 year old following Chronic Inhalation of Foreign Body
 Aliyu Ibrahim, Abdullahi Mubarak Zubair, Muhammad Halima Mono, Bello Nafisa,
 Rasheed Muhammad Haruna / NIGERIA
- 2 C.R. Encapsulating peritoneal sclerosis: A rare case report of intestinal obstruction Aljilly Salah, Yasin Ahmad / QATAR
- 3 E.E. The spectrum of fallopian tube infection; Radiology perspective Aljilly Salah, Ahmed Zahoor, Yasin Ahmad / QATAR
- 4 C.R. Right Ventricular Perforation Due To Migration Of a Ventricular Lead

 Amarfil María Eugenia, Brenes Castro José Manuel, Villalba Cortés Alejandro, Castells Buchle Sara,
 Matellini Mosca Briano, Colindres Carias Carlos Mauricio, Maneu Bernado Laura, Palmer Sancho Jaume / SPAIN
- 5 C.R. Sump Syndrome: A Rare Long-Term Complication of Choledochoduodenostomy

 Amarfil María Eugenia, Brenes Castro José Manuel, Villalba Cortés Alejandro, Renobales Barandiaran Nikola Joseba,

 Mas Fernandez Miguel, Sampedro Santaló Frederic, Mazzini Florindez Sandra / SPAIN
- 6 C.R. Jejunoileal Intussusception Induced By Ewing Sarcoma Of The Small Bowel With Liver, Peritoneal And Pulmonary Metastases Annibale Francesca, Taraschi Alessio Lino, Pascucci Luca, Morgillo Martina, Seccia Barbara, Basilico Raffaella / ITALY
- 7 C.R. A complete traumatic transection of cord spinalis, a case report Antonic Tatjana / SERBIA
- 8 S.P. Evaluation Of Cerebral Venous Sinus Thrombosis By Ct Examination At The Emergency Clinical Center Of Serbia Antonic Tatjana, Mircic Uros, Davidovic Kristina, Masulovic Dragan / SERBIA
- 9 E.E. Abdominopelvic oncologic emergencies: imaging manifestations
 Arico Francesco Marcello, Migliaccio Nicola, Turiaco Cristina, Pergolizzi Federica, Marino Maria Adele,
 Blandino Alfredo, Ascenti Giorgio, Sofia Carmelo / ITALY
- 10 C.R. Porto-mesenteric Venous Gas in a patient with Non-occlusive Mesenteric Ischemia: a case report

 Battaglia Caterina, Rizzuti Chiara, Giurdanella Marco, Turco Francesco, Bertucci Bernardo,
 Laganà Domenico / ITALY
- 11 C.R. Gastric obstruction due to irreducible hernia of gastric antrum Budiño Torres Sara, Rodríguez Castro José, <u>Da Silva Torres Marina</u>, Fernández Suárez Gemma, Cigarrán Sixto Helena, Uceda Andrés Elena, García Ramos Mateo / SPAIN
- 12 C.R. Pancreatic Duct Injury In A Child With Blunt Abdominal Trauma: A Case Report
 Carone Luisa, <u>Lungarotti Luca</u>, Prevedoni Gorone Maria Sole, Danesino Gian Marco, Pietrobono Luigi,
 Preda Lorenzo / ITALY
- 13 E.E. Role Of Imaging And Organization of Radiology Unit In A 2nd Level Emergency Department HUB Center For Major Trauma
 Carone Luisa, Danesino Gian Marco, Pietrobono Luigi, <u>Ballati Francesco</u>, Lungarotti Luca, Chiapparini Luisa, Preda Lorenzo / ITALY
- 15 C.R. A case of portal biliopathy in a young patient with portal cavernoma secondary to neonatal umbilical vein catheterization Cirimele Vincenzo, <u>D'Amone Giulia</u>, Quattrocchi Carlo Cosimo, Zobel Bruno Beomonte / ITALY
- 16 C.R. Acute thrombosis of the superior mesenteric artery Copic Jovana, Stevanovic Djokic Jovana, Dobrilovic Violeta / SERBIA



17 C.R. Midgut volvulus: a rare case of acute abdominal pain in adults

<u>Da Šilva Torres Marina,</u> Fernández Suárez Gemma, Guadalupe González Luis Miguel, Cigarrán Sexto Helena, Calvo Blanco Juan / SPAIN

18 E.E. Subdural collections in Shaken Baby Syndrome: a medicolegal challenge for radiologists

<u>Da Silva Torres Marina</u>, González Sánchez Susana, Martínez Camblor Luis, García Suárez Laura, Guadalupe González Luis Miguel, Anes González Gonzalo, Calvo Blanco Juan, Cigarrán Sexto Helena, Fernández Suárez Gemma / SPAIN

19 C.R. Massive retroperitoneal liposarcoma extending into inguinal canal and scrotum

<u>Djordjevic Marjana,</u> Kosanovic Tijana, Stojanovic Mirjana, Radosavljevic Sofija, Dobrilovic Violeta, Hajdarpasic Lejla, Radovanovic Miloš, Mijatovic Stefan / SERBIA

20 C.R. Spontaneous intramural hematoma of the ileum

<u>Dobric Marija</u>, Miskovic Bojana, Sekulic Danijela, Vasin Dragan, Masulovic Dragan / SERBIA

21 C.R. Isolated trans-hiatal colonic herniation as a rare cause of gastric obstruction

<u>Dobrilovic Violeta</u>, Adnadjevic Perica, Stojakov Dejan, Djordjevic Marjana, Copic Jovana, Radosavljevic Sofija, Hajdarpasic Lejla, Lalosevic Miodrag / SERBIA

22 C.R. Veno-occlusive mesenteric ischemia

<u>Fernández Suárez Gemma</u>, Rodríguez Castro José, Da Silva Torres Marina, Guadalupe González Luis Miguel, Calvo Blanco Juan, Cigarrán Sexto Helena, Gómez Gómez Paula, Fernández Fernández Cristina, Aranda Jarreta Sonia, Blanco Guindel María / SPAIN

23 C.R. Is it a stroke?

García Ramos Mateo, Budiño Torres Sara, Rodríguez Castro José, Romero Camacho Hernán Felipe, Fernández Suárez Gemma, Calvo Blanco Juan, Cigarrán Sexto Helena, Da Silva Torres Marina, Aranda Jarreta Sonia, <u>Guadalupe Luis Miguel</u>, Corujo Murga Pablo, Martínez-Cachero García Miguel, Soto Fernández Marina, González Lafuente Elena, Fuentes Castañón David, Bazurto Pinoargote Darwin Antonio, González Hompanera Nerea, Gómez Gómez Paula, Noriega Pablo, Martínez Camblor Luis, Blanco Guindel María, Uceda Andrés Elena / SPAIN

24 C.R. Stabbed by my brother-in-law

García Ramos Mateo, Rodríguez Castro José, Budiño Torres Sara, Romero Camacho Hernán Felipe, Fernández Suárez Gemma, Calvo Blanco Juan, Cigarrán Sexto Helena, Da Silva Torres Marina, Aranda Jarreta Sonia, Guadalupe Luis Miguel, Corujo Murga Pablo, Martínez-Cachero García Miguel, Soto Fernández Marina, Gonzalez Lafuente Elena, Gómez Gómez Paula, Fuentes Castañón David, Bazurto Pinoargote Darwin Antonio, González Hompanera Nerea, Uceda Andrés Elena / SPAIN

25 C.R. Carotid web as an uncommon cause of ischemic stroke in young patient

Gomez Virginia, Arenaza Gorka / SPAIN

26 C.R. Traumatic Aortic Transection: Case Report

<u>Guadalupe González Luis Miguel</u>, Da SiÍva Torres Marina, Calvo Blanco Juan, Cigarrán Sexto Helena, Aranda Jarreta Sonia, Fernández Suárez Gemma / SPAIN

27 C.R. Emphysematous pancreatitis: The role of CT for early detection

<u>Hajdarpasic Lejla</u>, Lukic Gordana, Dobrilovic Violeta, Milanovic Miljan, Djordjevic Marjana, Lalosevic Miodrag, Radosavljevic Sofija / SERBIA

28 C.R. The Role Of CT In Esophageal Perforation With Consequential Mediastinitis Following Bone

Swallow-Report Of Two Cases With Different Clinical Outcomes

<u>Jankovic Aleksandra</u>, Vasin Dragan, Djuric-Stefanovic Aleksandra, Mitrovic Jovanovic Milica, Saponjski Dusan, Stosic Katarina, Milosevic Stefan, Djokic Kovac Jelena / SERBIA

29 S.P. Impact of electric scooter trauma in the department of emergency radiology of an Italian metropolitan city:

epidemiology characteristics and pattern of injuries

Leone Edoardo, Ferrari Riccardo, Trinci Margherita, Galluzzo Michele / ITALY

30	C.R. Acute gastric volvulus (GV): Case report		
		Llinás Arce Marta, Rozenfeld Kim, Forner Giner Juana	/ SPAIN

31 S.P. New quantitative ultrasound technology for the automatic assessment of healthy and pathological lung status: useful in emergency settings

<u>Ianniello Stefania</u>, Lombardi Fiorella Anna, Franchini Roberto, Morello Rocco, Fusco Nicoletta, Casciaro Ernesto, Di Paola Marco, Casciaro Sergio / ITALY

32 C.R. Perforated Meckel diverticulum: why is radiology important for rapid diagnosis?

Maricic Bojana, Vasin Dragan, Stanisic Nevena, Miskovic Bojana, Dobric Marija, Masulovic Dragan / SERBIA

- 33 C.R. Microscopic polyagiitis presenting with large hematomas iatrogenic and spontaneous Markovic Danilo, Vukmirovic Jelica, Vasin Dragan / SERBIA
- 34 E.E. Traumatic diaphragmatic injuries (TDI)

<u>Mastandrea Marco</u>, Veri Daniele, Mancò Giovanni, Servietti Martina, Mereu Manuela, Patea Rosa Lucia, Caulo Massimo / ITALY

35 E.E. Ultrasound Diagnostic Challenges Of The Stomach In The Emergency Center

Milenkovic Sara, Tomic Tijana, Jovandic Biljana / SERBIA

- 36 C.R. Double gallbladder complicated with cholelithiasis and acute cholecystitis

 Milosevic Stefan, Stosic Katarina, Saponjski Dusan, Mitrovic-Jovanovic Milica, Jankovic Aleksandra, Lazic Ljubica, Kovac Jelena, Djuric-Stefanovic Aleksandra / SERBIA
- 37 C.R. Mechanical Thrombectomy Following Mid-Basilar Artery Thromboembolic Occlusion Mircic Uroš, Vitoševic Filip, Antonic Tatjana, Mašulovic Dragan / SERBIA
- 38 E.E Bedside Lung Ultrasound: Quick Answer For Respiratory Failure
 Miškovic Bojana, Dobric Marija, Kovacevic Željka, Cecez Slavica, Ilic Jovana, Ilic Ivan, Milenkovic Sara,
- Vasin Dragan, Mašulovic Dragan / SERBIA

 39 C.R. Budd-Chiari syndrome
- 40 E.E. Imaging presentation and urgent therapeutic management of pancreatitis vascular complications:

A single center experience <u>Mitrovic Milica</u>, Kovac Jelena, Djuric-Stefanovic Aleksandra, Miloševic Stefan, Stošic Katarina, Saponjski Dusan, Jankovic Aleksandra, Cvetic Vladimir / SERBIA

- 41 C.R. Urgent endovascular management of multiple bleeding sites in pancreaticoduodenal arterial arch: What is behind?

 <u>Lukic Borivoje</u>, Mitrovic Milica, Vasin Dragan, Sedlar Ljubica, Miletic Marko, Masulovic Dragan,
 Cvetic Vladimir / SERBIA
- 42 C.R. Not a simple gastritis

<u>Moreira Cabréra Maricela</u>, Martínez Porras Carmen, Zambrana Aguilar Lucía, Lozano Gómez Mariano, Zitan Laila, Pérez Oller Laura, Ibañez Victoria / SPAIN

Miškovic Bojana, Dobric Marija, Pavlovic Aleksandar, Vasin Dragan, Popovic Dušan, Mašulovic Dragan / SERBIA

43 C.R. Surprise! It is not aortic dissection

<u>Moreira Cabrera Maricela</u>, Martínez Porras Carmen, Zitan Saidi Laila, Lozano Gómez Mariano, Ibañez Victoria, Pérez Oller Laura / SPAIN

- 44 C.R. Organo-axial gastric volvulus resulted in cardiac compression, gastric and renal ischemia
 Pavlovic Aleksandar, Miskovic Bojana, Vukmirovic Jelica, Plojovic Tarik, Vasin Dragan, Masulovic Dragan / SERBIA
- **45 C.R.** Evolving paradigm in the treatment of complex tandem occlusion: clinical case report and literature review Petrovic Dusan, Nestorovic Dragoslav / SERBIA



46 C.R.	Spontaneous Rupture of a Previously Undiagnosed Hepatocelullar Carcinoma Plojovic Tarik, Pavlovic Aleksandar, Niševic Miodrag, Vasin Dragan / SERBIA
47 C.R.	A rare case of otomastoiditis complicated by pneumocephalus, meningitis and

- R. A rare case of otomastoiditis complicated by pneumocephalus, meningitis and cerebritis <u>Prenc Matea</u>, Meštrovic Marija, Zadravec Dijana, Smoljan Basuga Mia / CROATIA
- **48 C.R.** Role of multi-phase CT angiography in non-traumatic sub-arachnoid hemorrhage Pruneddu Roberta, Amadu Antonio Matteo, Profili Stefano Giorgio Filippo, Scaglione Mariano / ITALY
- 49 C.R. Approach to the diagnosis of brain death in Emergency Radiology
 Rodríguez Castro José, García Ramos Mateo, Fernández Suárez Gemma, Calvo Blanco Juan,
 Cigarrán Sexto Helena, Meilán Martínez Ángela, Martínez Camblor Luis, Budiño Torres Sara / SPAIN
- 50 C.R. Contributions of Dual Energy CT in the diagnosis of gangrenous cholecystitis

 Rodríguez Castro José, Budiño Torres Sara, Fernández Suárez Gemma, Calvo Blanco Juan,
 Cigarrán Sexto Helena, Del Castillo Arango Karen, Martínez-Cachero García Miguel, Uceda Andrés Elena / SPAIN
- 51 C.R. Focal rupture of unstable ascending aortic aneurysm with cardiac tamponade Rosa Chiara / ITALY
- 52 C.R. Tolosa-Hunt Syndrome (THS): From misdiagnosis to successful recognition through radiologic imaging Rozenfeld Kim, Herraez Cervera Brian, Llinás Arce Marta, Forner Giner Juana / SPAIN
- 53 E.E. Imaging of Intimate Partner Violence Essentials for Emergency Radiologists
 Ruder Thomas, Fridle Chantal, Blunier Simone, Eichenberger Susanne, Zech Wolf-Dieter,
 Wagner Franca / SWITZERLAND
- **54 C.R.** Perforated jejunal diverticulitis as cause of acute abdominal pain Sedlar Ljubica, Krsic Nedzad, Vukmirovic Jelica, Vasin Dragan / SERBIA
- 55 S.P. One-year experience with vascular disorders of the small intestine in patients of the Emergency Room of University Clinical Center of Serbia
 Spasojevic Natalija, Vasin Dragan, Hasanagic Sanela, Mitrovic Milica, Masulovic Dragan / SERBIA
- 56 C.R. A rare case of Perihepatitis associated with a perforated gastric peptic ulcer with hiatal hernia type 3- The role of CT Stanisic Nevena, Mijovic Ksenija, Maricic Bojana, Sedlar Ljubica, Vasin Dragan, Masulovic Dragan / SERBIA
- 57 C.R. Post traumatic splenic Pseudoaneurysms: an example of wrong management
 Taraschi Alessio Lino, Seccia Barbara, Pascucci Luca, Morgillo Martina, Annibale Francesca, Basilico Raffaella / ITALY
- 58 C.R. Intestinal Nonrotation: A Rare Cause of Intestinal Obstruction in Adults Complicated by Peritonitis due to a Ventriculoperitoneal Shunt Infection

 Trajkovic Katarina, Vasin Dragan, Zakošek Miloš, Sedlar Ljubica, Mašulovic Dragan / SERBIA
- 59 S.P. The role and efficiency of endovascular treatment in acute ischemic stroke Türkoglu Saim, Akdeniz Hüseyin / TURKEY
- 60 C.R. A dramatic case of necrotizing fasciitis
 Uceda Andrés Elena, Budiño Torres Sara, Martín García Sara, <u>Calvo Blanco Juan</u>, Rodríguez Castro José,
 García Ramos Mateo / SPAIN
- 61 E.E. CT Angiography: First-Line Option For The Diagnosis Of Acute Gastrointestinal Bleeding
 Vasin Dragan, Tomic Tijana, Jovandic Biljana, Vukmirovic Jelica, Mijovic Ksenija, Maricic Bojana, Pavlovic Aleksandar,
 Mašulovic Dragan / SERBIA
- 62 E.E. Rapid Diagnosis Of Pneumoperitoneum: Why is Ultrasound Good?

 Vasin Dragan, Sedlar Ljubica, Sekulic Danijela, Hasanagic Sanela, Stanišic Nevena, Spasojevic Natalija,
 Mašulovic Dragan / TURKEY

- 63 C.R. Middle lobe ischemia secondary to surgical amputation of the middle lobar artery
 Villalba Cortés Alejandro, Oliva Ibarz Javier, Colindres Carias Mauricio, Matellini Mosca Briano,
 Renobales Barandiaran Nikola, Sampedro Santalo Frederic / SPAIN
- 64 C.R. Portal venous gas: a case on emphysematous infection associated with acute pancreatitis with pylephlebitis and hepatic necrosis
 Villalba Cortés Alejandro, Palmer Sancho Jaume, Castells Buchle Sara, Maneu Bernado Laura,

Amarfil María Eugenia, Mas Fernández Miguel, Brenes Jose Manuel / SPAIN



Scientific & Case Reports

22 September

Session 1	, Worksh	op Room
-----------	----------	---------

Moderator: M. de la Hoz Polo

- 11:15 A case of portal biliopathy in a young patient with portal cavernoma secondary to neonatal umbilical vein catheterization Cirimele Vincenzo, Rome / ITALY
- 11:21 A rare case of otomastoiditis complicated by pneumocephalus, meningitis and cerebritis
 Prenc Matea, Zagreb / CROATIA
- 11:27 Approach to the diagnosis of brain death in Emergency Radiology Rodríguez Castro José, Oviedo / SPAIN
- 11:35 Bedside Lung Ultrasound: Quick Answer For Respiratory Failure Miškovic Bojana, Belgrade / SERBIA
- 11:41 Budd-Chiari syndrome Miškovic Bojana, Belgrade / SERBIA
- 11:47 Carotid web as an uncommon cause of ischemic stroke in young patient Gomez Virginia, San Sebastian / SPAIN
- 11:53 Emphysematous pancreatitis: The role of CT for early detection Hajdarpasic Lejla, Belgrade / SERBIA
- 11:59 Gastric obstruction due to irreducible hernia of gastric antrum Budiño Torres Sara, Oviedo / SPAIN
- 12:07 Imaging of Intimate Partner Violence Essentials for Emergency Radiologists Ruder Thomas, Bern / SWITZERLAND
- 12:13 Is it a stroke?
 García Ramos Mateo, Oviedo / SPAIN
- **12:19** Isolated trans-hiatal colonic herniation as a rare cause of gastric obstruction Dobrilovic Violeta, Belgrade / SERBIA
- 12:25 Jejunoileal Intussusception Induced By Ewing Sarcoma Of The Small Bowel With Liver, Peritoneal And Pulmonary Metastases
 Annibale Francesca, Chieti / ITALY
- 12:31 Microscopic polyagiitis presenting with large hematomas iatrogenic and spontaneous Markovic Danilo, Belgrade / SERBIA
- 12:37 Not a simple gastritis
 Moreira Cabrera Maricela, Almeria / SPAIN
- 12:45 Penetrating trauma management in emergency radiology Magliocchetti Simona, Roma / ITALY
- 12:51 Perforated jejunal diverticulitis as cause of acute abdominal pain Sedlar Ljubica, Belgrade / SERBIA
- 12:57 Spontaneous intramural hematoma of the ileum Dobric Marija, Belgrade / SERBIA

13:05	Subdural collections in Shaken Baby Syndrome: a medicolegal challenge for radiologists
	Da Silva Torres Marina, Oviedo / SPAIN

13:11 Surprise! It is not aortic dissection Moreira Cabrera Maricela, Almeria / SPAIN

13:17 Traumatic Aortic Transection: Case Report Guadalupe González Luis Miguel, Oviedo / SPAIN

13:23 Urgent endovascular management of multiple bleeding sites in pancreaticoduodenal arterial arch: What is behind? Mitrovic Milica, Belgrade / SERBIA

Session 2, Lecture Room

Moderator: R. Basilico

16:45 Contributions of Dual Energy CT in the diagnosis of gangrenous cholecystitis Rodríguez Castro José, Oviedo / SPAIN

- 16:51 Evaluation Of Cerebral Venous Sinus Thrombosis By Ct Examination At The Emergency Clinical Center Of Serbia Antonic Tatjana, Belgrade / SERBIA
- 16:59 Impact of electric scooter trauma in the department of emergency radiology of an Italian metropolitan city: epidemiology characteristics and pattern of injuries Leone Edoardo, Rome / ITALY
- 17:07 Intestinal Nonrotation: A Rare Cause of Intestinal Obstruction in Adults Complicated by Peritonitis due to a Ventriculoperitoneal Shunt Infection

 Trajkovic Katarina, Belgrade / SERBIA
- 17:13 Middle lobe ischemia secondary to surgical amputation of the middle lobar artery Villalba Cortés Alejandro, Barcelona / SPAIN
- 17:19 New quantitative ultrasound technology for the automatic assessment of healthy and pathological lung status: useful in emergency settings Lombardi Fiorella Anna, Lecce / ITALY
- 17:27 Organo-axial gastric volvulus resulted in cardiac compression, gastric and renal ischemia Pavlovic Aleksandar, Belgrade / SERBIA
- 17:33 Post traumatic splenic pseudoaneurysms: an example of wrong management Taraschi Alessio Lino, Chieti / ITALY
- 17:39 Role of multi-phase CT angiography in non-traumatic sub-arachnoid hemorrhage Pruneddu Roberta, Sassari / ITALY
- 17:45 Sump Syndrome: A Rare Long-Term Complication of Choledochoduodenostomy Amarfil María Eugenia, Barcelona / SPAIN
- 17:51 The role and efficiency of endovascular treatment in acute ischemic stroke Türkoglu Saim, Van / TURKEY
- 17:59 Tolosa-Hunt Syndrome (THS): From misdiagnosis to successful recognition through radiologic imaging Rozenfeld Kim, Valencia / SPAIN
- 18:05 Traumatic diaphragmatic injuries (TDI) Mastandrea Marco, Chieti / ITALY



23 September

Sessi	ion 3	Wor	kshoi	p Room
ンてつつ		, VVOI	Valio	

Moderator: E. Dick

- 15:00 Abdominopelvic oncologic emergencies: imaging manifestations
 Arico Francesco Marcello, Messina / ITALY
- 15:08 Double gallbladder complicated with cholelithiasis and acute cholecystitis
 Milosevic Stefan, Belgrade / SERBIA
- 15:14 Imaging presentation and urgent therapeutic management of pancreatitis vascular complications:
 A single center experience
 Mitrovic Milica, Belgrade / SERBIA
- 15:22 Massive retroperitoneal liposarcoma extending into inguinal canal and scrotum Djordjevic Marjana, Belgrade / SERBIA
- 15:28 Mechanical Thrombectomy Following Mid-Basilar Artery Thromboembolic Occlusion Mircic Uroš, Belgrade / SERBIA
- 15:34 Midgut volvulus: a rare case of acute abdominal pain in adults
 Da Silva Torres Marina, Oviedo / SPAIN
- 15:40 Obstetric Emergencies: The Pivotal Role Of Interventional Radiology Carriero Serena, Milan / ITALY
- 15:48 One-year experience with vascular disorders of the small intestine in patients of the Emergency Room of University Clinical Center of Serbia Spasojevic Natalija, Belgrade / SERBIA
- 15:56 Pancreatic Duct Injury In A Child With Blunt Abdominal Trauma: A Case Report Carone Luisa, Pavia / ITALY
- 16:02 Perforated Meckel diverticulum: why is radiology important for rapid diagnosis? Maricic Bojana, Belgrade / SERBIA
- 16:08 Portal venous gas: a case on emphysematous infection associated with acute pancreatitis with pylephlebitis and hepatic necrosis
 Villalba Cortés Alejandro, Barcelona / SPAIN
- 16:14 Right Ventricular Perforation Due To Migration Of a Ventricular Lead Amarfil María Eugenia, Barcelona / SPAIN
- 16:20 Spontaneous Rupture of a Previously Undiagnosed Hepatocelullar Carcinoma Plojovic Tarik, Belgrade / SERBIA
- 16:26 The Role Of CT In Esophageal Perforation With Consequential Mediastinitis Following Bone Swallow-Report Of Two Cases With Different Clinical Outcomes Jankovic Aleksandra, Belgrade / SERBIA

CME Accreditation

The ESER Annual Scientific Meeting 2022, Rome, Italy, 22/09/2022-23/09/2022 has been accredited by the European Accreditation Council for Continuing Medical Education (EACCME®) with 11 European CME credits (ECMEC®s).

Each medical specialist should claim only those hours of credit that he/she actually spent in the educational activity.

Through an agreement between the Union Européenne des Médecins Spécialistes and the American Medical Association, physicians may convert EACCME® credits to an equivalent number of AMA PRA Category 1 CreditsTM. Information on the process to convert EACCME® credit to AMA credit can be found at www.ama-assn.org/education/earn-credit-participationinternational-activities.

Live educational activities, occurring outside of Canada, recognised by the UEMS-EACCME® for ECMEC®s are deemed to be Accredited Group Learning Activities (Section 1) as defined by the Maintenance of Certification Program of the Royal College of Physicians and Surgeons of Canada.

Please find below the breakdown of ECMEC®s per day:

22.09.2022 - 5.00 23.09.2022 - 6.00

Disclosure Statement

Potential Conflict of Interest Disclosures

It is the policy of the ESER - European Society of Emergency Radiology to ensure balance, independence, objectivity, and scientific rigour in the congress programme. Knowledge of possible relationships with sponsors of any kind is mandatory in order to reinforce the educational and scientific message and to relieve any suspicion of bias.

Any potential conflict of interest involving the organising committee should be made known so that the audience may form their own judgements about the presentation with a full disclosure of the facts.

It is for the audience to determine whether the presenter's external interest may reflect a possible bias in either the work carried out or the conclusions presented.

The ESER 2022 congress president, Dr. Raffaella Basilico, did not disclose any relationships.



General Information

Congress Venue

Università Pontificia Urbaniana Via Urbano VIII, 16 00120 Vatican City Rome, Italy

Organizing Secretariat

Non Solo Meeting Via Cesare Battisti, 31 65122 Pescara, Italy info@nsmcongressi.it www.nsmcongressi.it

Onsite Congress Office

In case of any questions, kindly consult the NON SOLO MEETING registration desk, staff persons will be happy to assist you.

Conference Language

The meeting will be held in English. No simultaneous translation will be offered.

Badge

You are kindly asked to keep your badge visible on the congress grounds at all time.

App

For interactive participation in ESER Annual Scientific Meeting 2022, we kindly ask to use the dedicated DEEP App

It will be the passe partout for check-ins and various interactions so be sure to download it and create your account.

1. Search, download and install the app DEEP



or framing the QrCode









NB: Make sure to enable push notifications to stay informed!

2. CREATE PERSONAL ACCOUNT

- a) Open the DEEP App.
- b) Click on create account
- c) Enter all data and click on REGISTER

Upon completion you will receive

a confirmation email with login information

3. LOGIN

Enter your credentials and event PIN: ESER

4. FUNCTIONALITY

Once logged in you have access to the APP with full functionality, while registration will be available from september 20.

After registration, enter "Sign Up" to get the QR Code to present at accreditation.

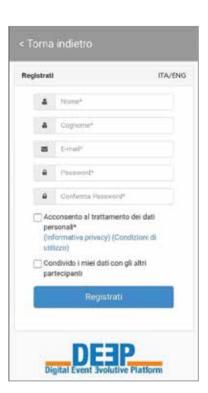



Media Center

The media center is located in the back of the Auditorium. Trained staff will be available to assist you with the equipment. The media center should only be used for a test run of your presentation(s).

Certificate of Attendance

The Certificate of Attendance/CME Accreditation will be handed out at the registration desk on the last congress day.

Registration fee for delegates includes:

- admittance to all scientific sessions
- admittance to the industry exhibition
- congress programme and abstracts
- certificate of attendance
- coffee breaks and light lunches



LIVE EXPERT SYMPOSIUM

Spectral Imaging Benefits In The Emergency Ward



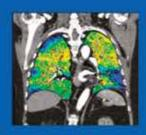

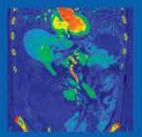

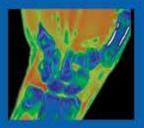

Dual-energy CT with Gemstone™ Spectral Imaging is a growing imaging technique that is proving to provide benefits in the detection and characterization of pathology across a wide variety of clinical areas. Latest technology advancements are opening new possibilities in Emergency Imaging.



Rome, Friday 23 September, 2022

1:00 PM - 1:30 PM (CEST)

LECTURER



Dr. Nieboer Koenraad

Emergency Radiologist and Senior Staff Member in the Department of Radiology of the Universitair Ziekenhuis Brussel

Medical Degree at the Vrije Universiteit Brussel in 2002 and followed residency in the Middelheim Ziekenhuis in Antwerp and the Universitair Ziekenhuis Brussel.



Guidelines for speakers

- You are kindly requested to submit your presentation one hour before your session starts at the latest (USB sticks are recommended).
- All presentations have to be uploaded to the conference IT-system. No personal computer will be accepted for projection.
- Please be at the lecture room at the latest five minutes prior to the start of your session and identify yourself to the moderator(s).
- Kindly observe your presentation time. Exceeding the time limit will not be accepted and the moderator(s) are requested to stop presentations in such cases.

Onsite Payment

Onsite payment can only be made by credit card (Visa or Mastercard) or in cash (Euro). No other payment facilities like cheques, etc. will be accepted.

Name Changes

Name changes will be treated like the cancellation of the registration and a new registration of the other participant.

Recordina

Photo, video or audio-recording of any sessions or presentations is not allowed without the speaker's/organiser's prior written permission.

Filming and Photography

We would like to inform you that there may be filming and photography during the Annual Meeting. Photographs taken during ESER 2022 may be used for the society's social media channels and/or the website.

Follow us on Twitter

Share your experience with us using the hashtag #eser2022. You can follow us via @ESERadiology

Mobile Phones

Please do not forget to switch off your mobile phones before entering any of the lecture rooms.

Safety

The safety of all congress delegates and participants is of utmost importance to ESER and NON SOLO MEETING. Security measures and precautions at the ESER venue have been tightened to ensure maximum security for all attendees. Badges must be worn visibly on the congress grounds at all times.

Disclaimer/Liability

ESER and NON SOLO MEETING cannot accept any liability for the acts of the suppliers to this meeting or the attendees' safety while travelling to or from the congress. All participants and accompanying persons are strongly advised to carry adequate travel and health insurance, as ESER and NON SOLO MEETING cannot accept liability for accidents or injuries that may occur. ESER and NON SOLO MEETING are not liable for personal injury and loss or damage of private property.

Note

The ordinance effective from 1st May 2022 includes the recommendation to use respiratory protective equipment in all enclosed places that are public or open to the public. Non Solo Meeting to ensure the safety of the Congress strongly recommends the use of the FFP2 mask during the event.

Experience with AI tool for ICH detection

Industry symposium at ESER on September 22nd at 1:00 PM





Dr. Laura Oleaga, Hospital Clinic Barcelona

We look forward to welcoming you in Rome at ESER 2022 to our industry symposium focused on how the use of artificial intelligence can help emergency radiologists prioritize most urgent cases. Dr. Oleaga will present her experience with syngo.CT Brain Hemorrhage – Al tool that automatically detects intracranial bleedings – particularly how the application aids at increasing radiologists diagnostic confidence and speed up patients diagnostic pathway.

Join us at our Industry symposium!

siemens-healthineers.com/acute-care





The ESER Annual Scientific Meeting 2022 is kindly sponsored by

GE Healthcare











Industry Slots/Symposium

Thursday, September 22, 13:00-13:30Experience with AI tool for ICH detection
Dr. L. Oleaga, Hospital Clinic Barcelona (Spain)



Friday, September 23, 13:00-13:30 Spectral imaging benefits in the emergency ward Dr. K. Nieboer, Ziekenhuis University Brussels (Belgium) GE Healthcare





Organizing Secretariat

Via C.Battisti, 31 - 65122 Pescara Tel. 085 295166 - Fax 085 295162 www.nsmcongressi.it info@nsmcongressi.it

www.nsmcongressi.it/evento/eser2022

ESER
European Society of
Emergency Radiology
Am Gestade 1
1010 Vienna | Austria
phone +43 1 5334064-927
office@eser-society.org